Cranial Differences



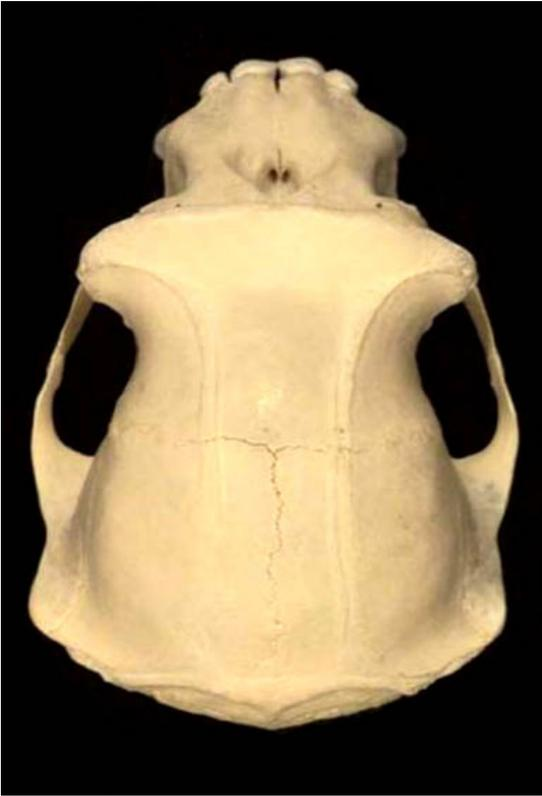

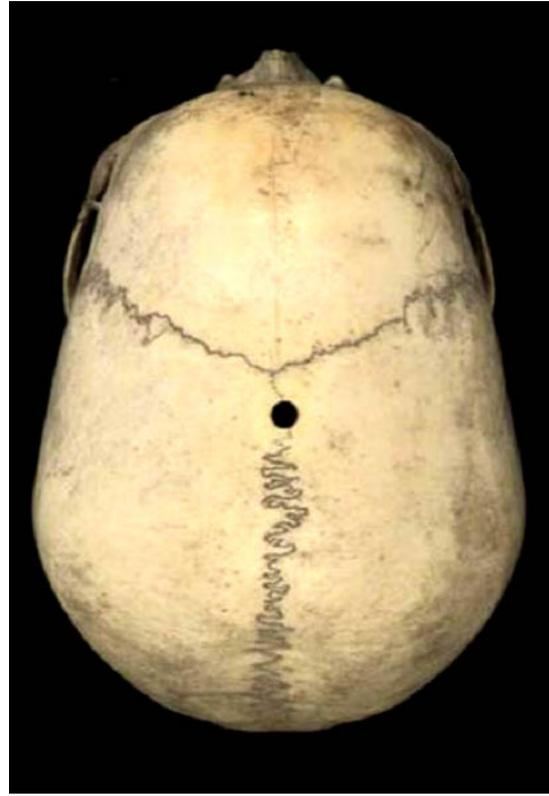

Cranial Differences



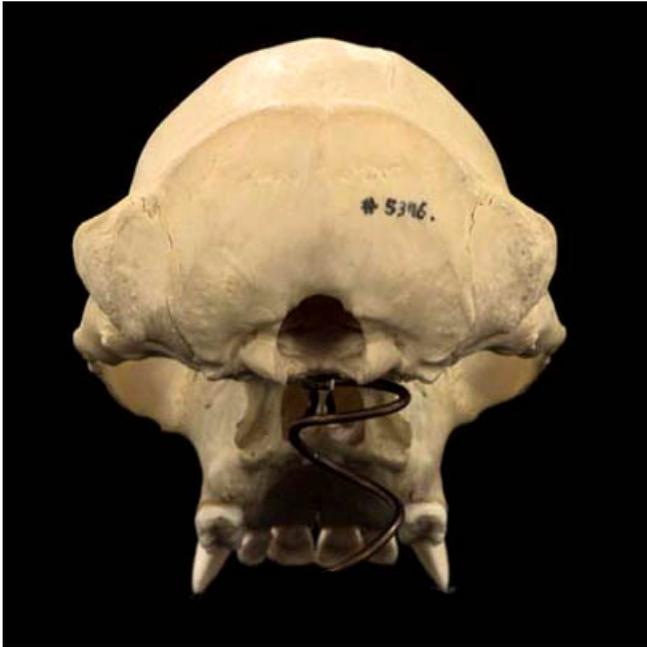

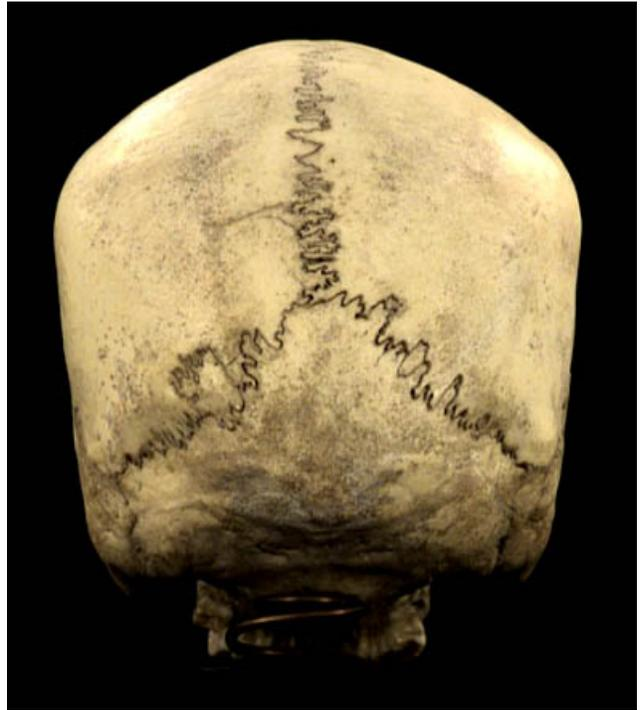

Cranial Differences



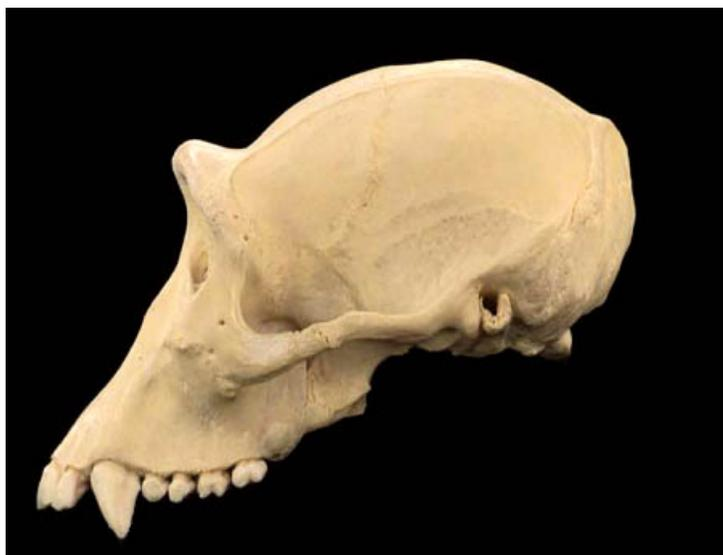

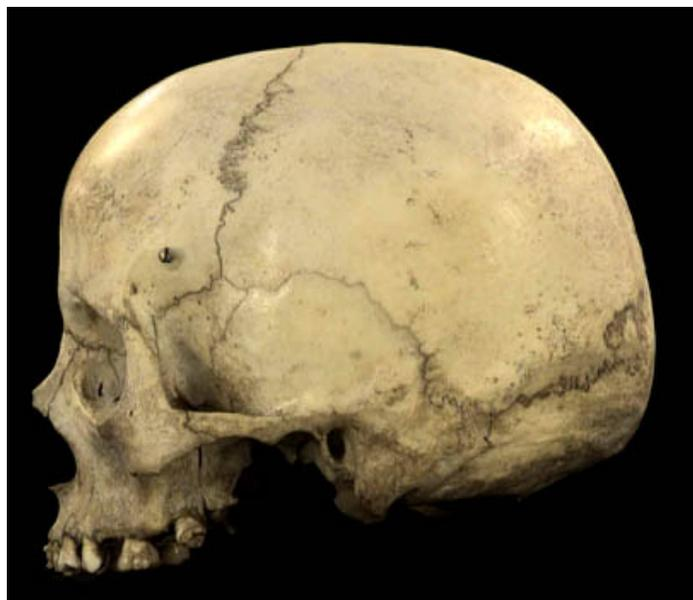

Cranial Differences



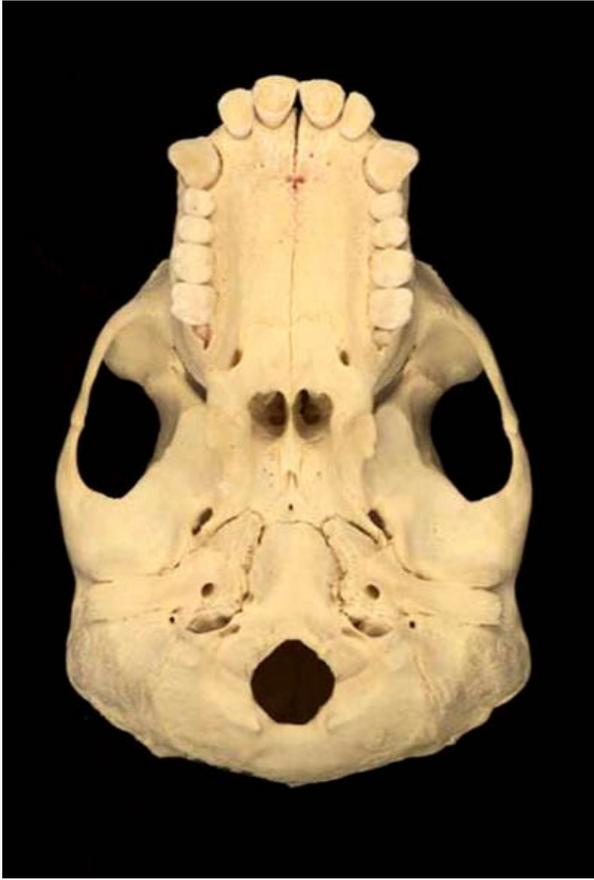

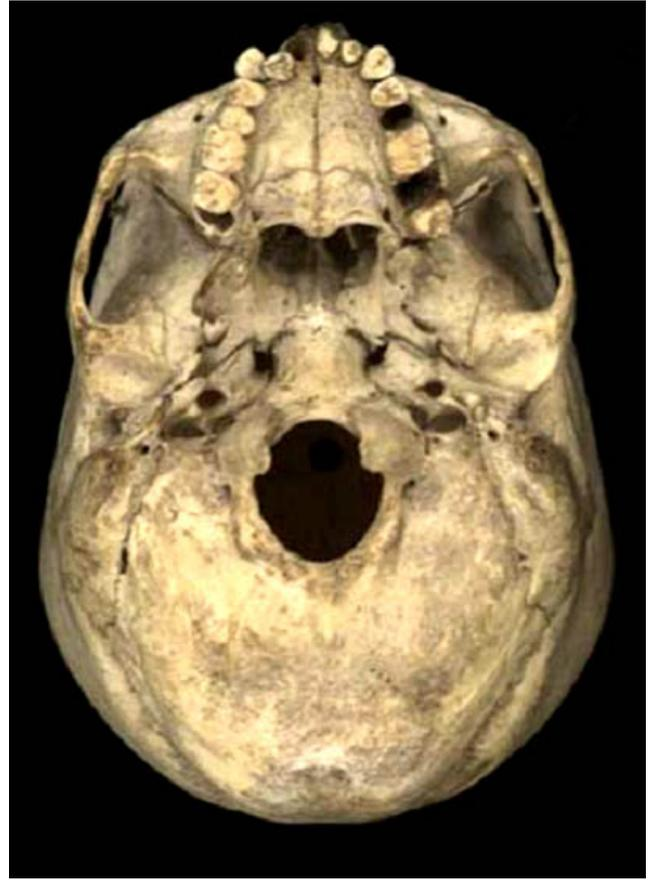

Cranial Differences



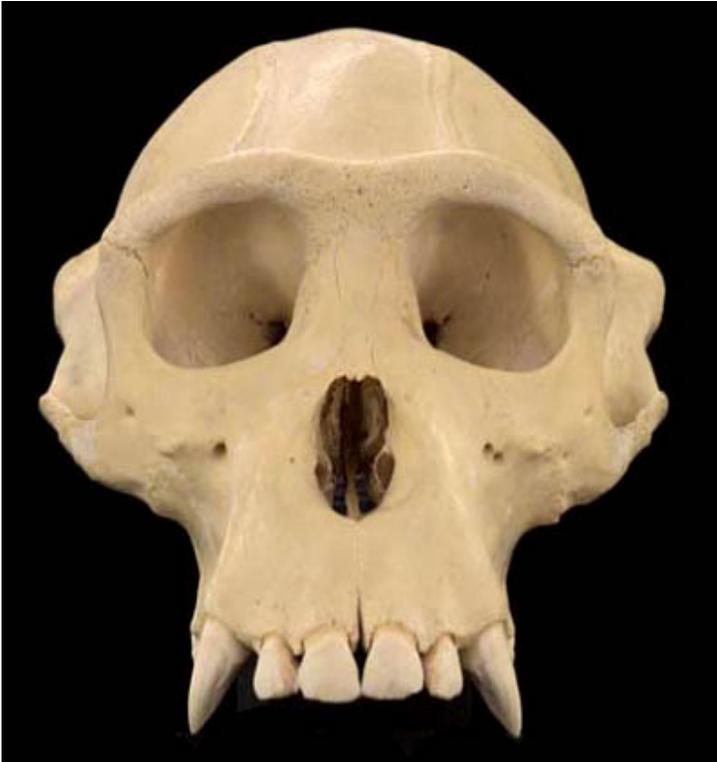

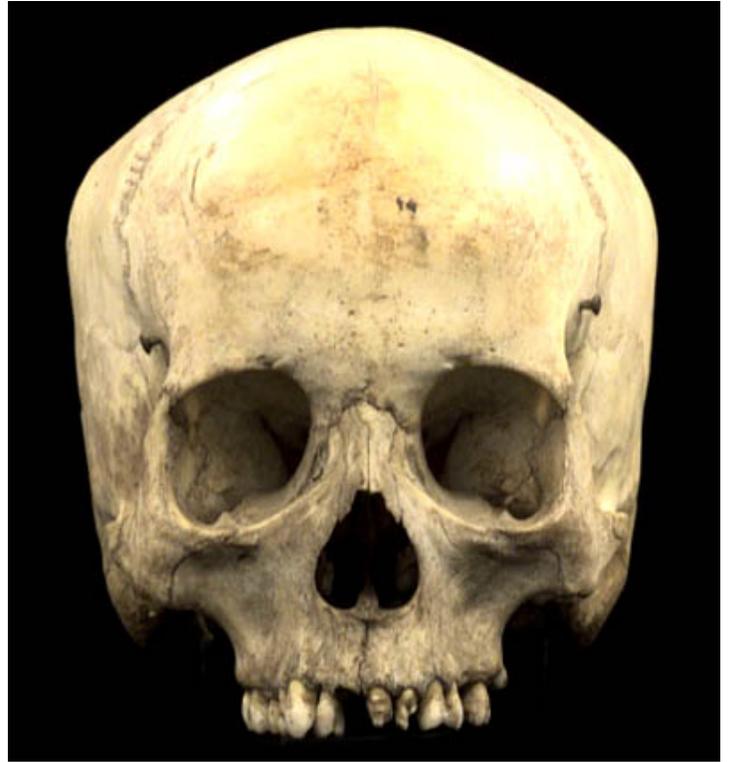

Vertebral & Thorax Differences



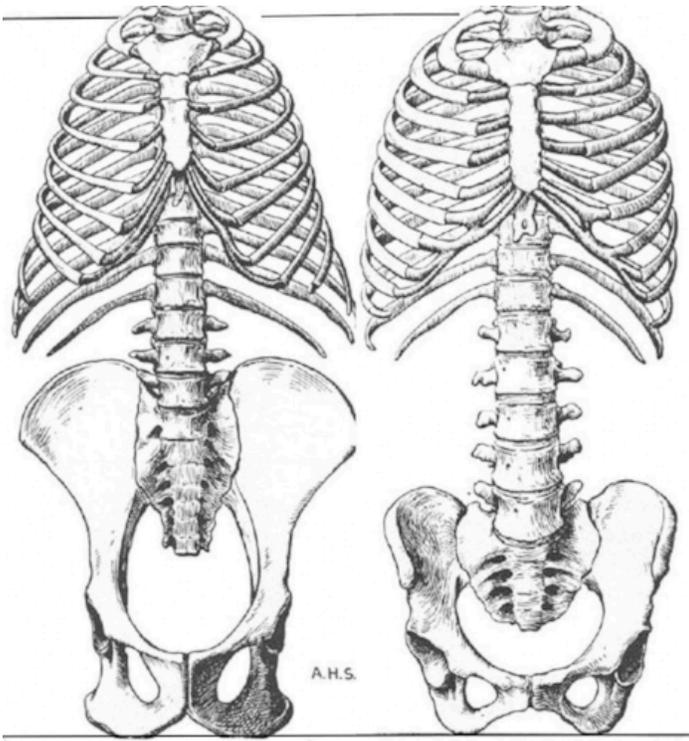

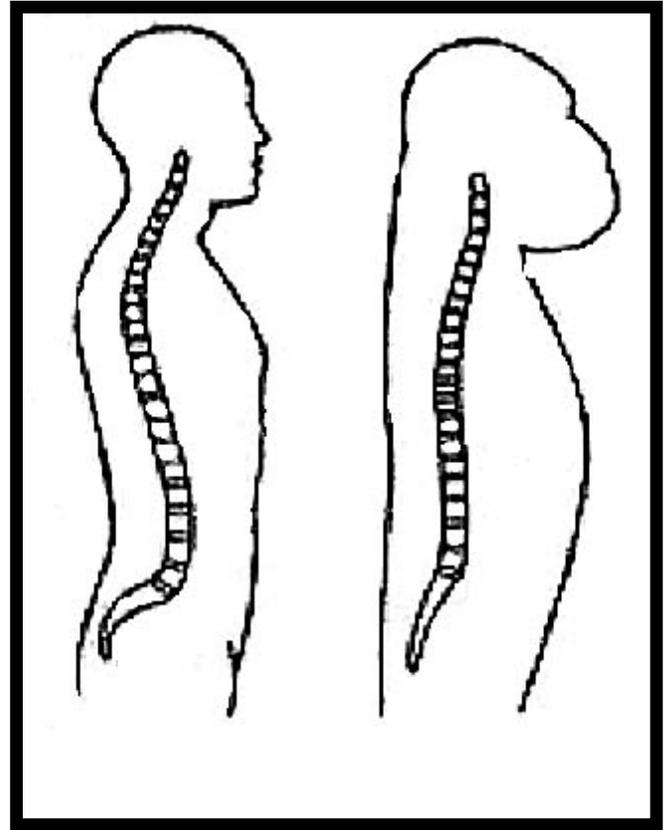

Pelvic Differences



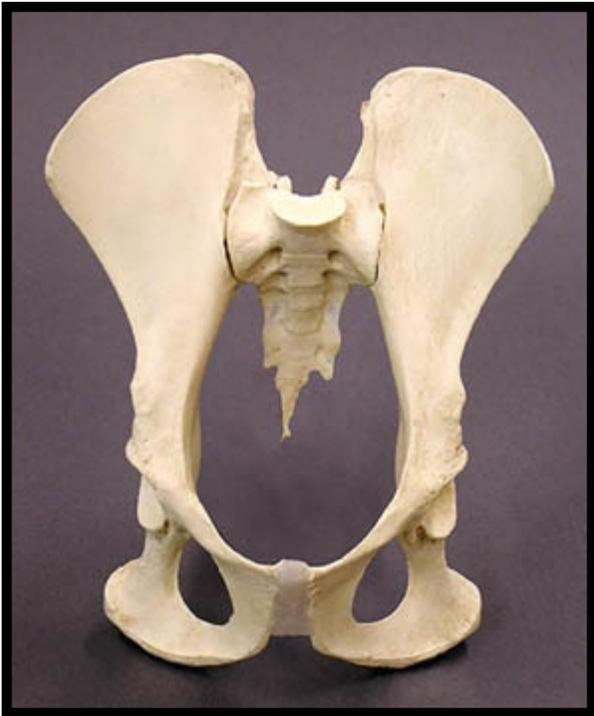

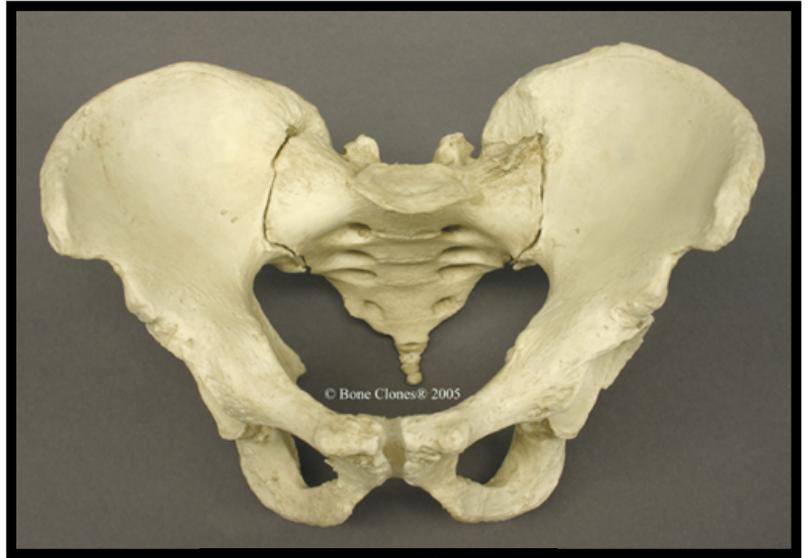

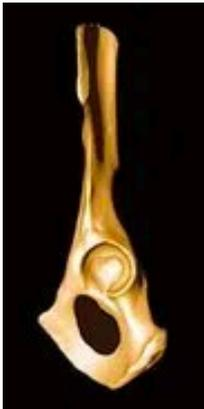

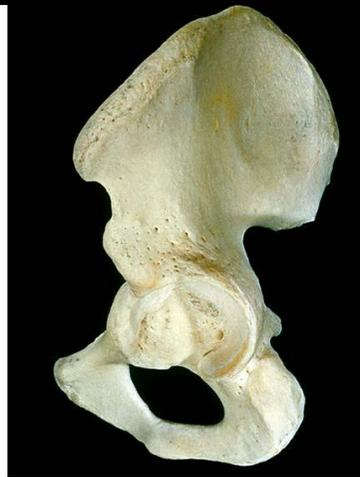

Femoral Differences



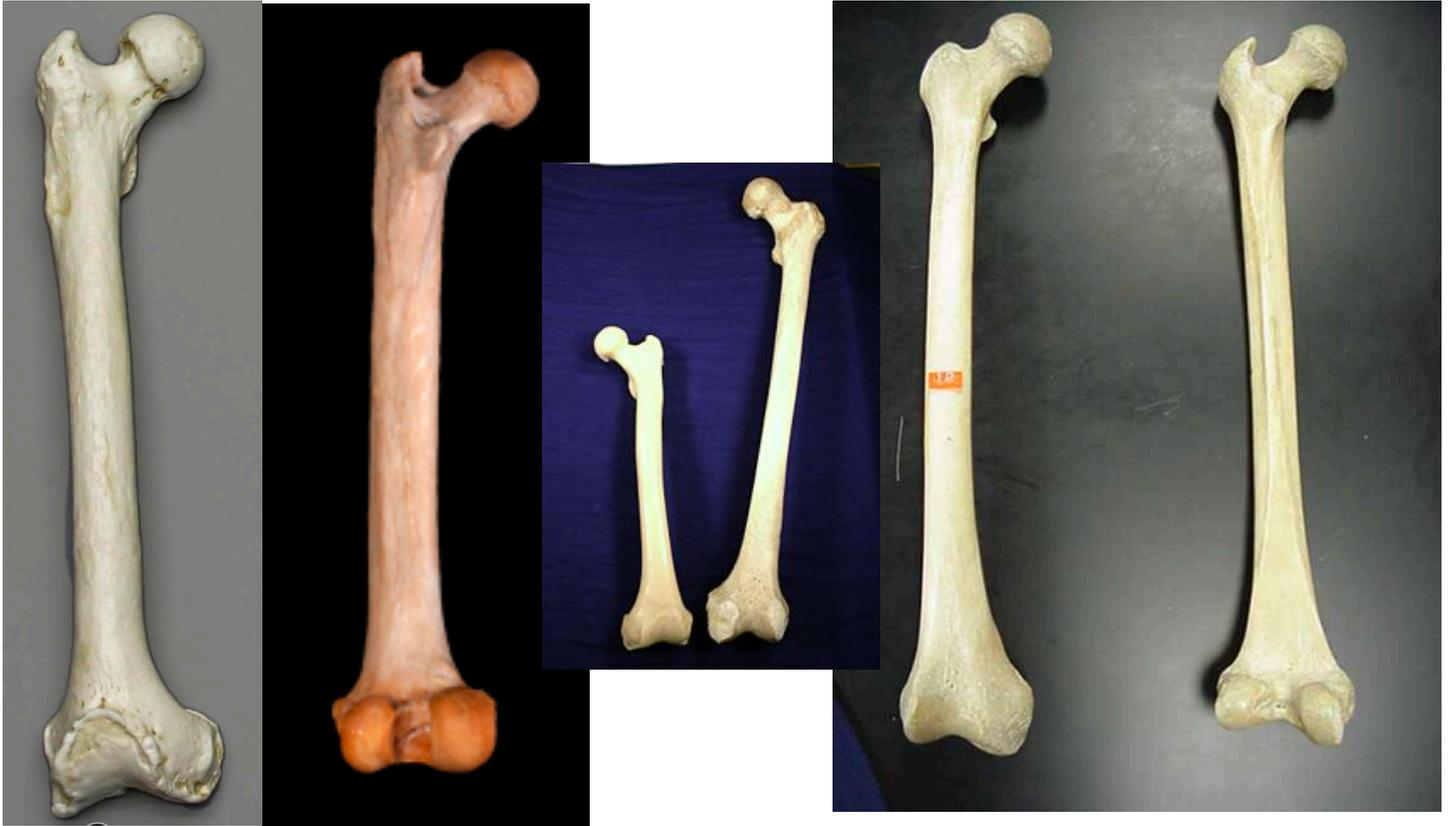

Foot Differences



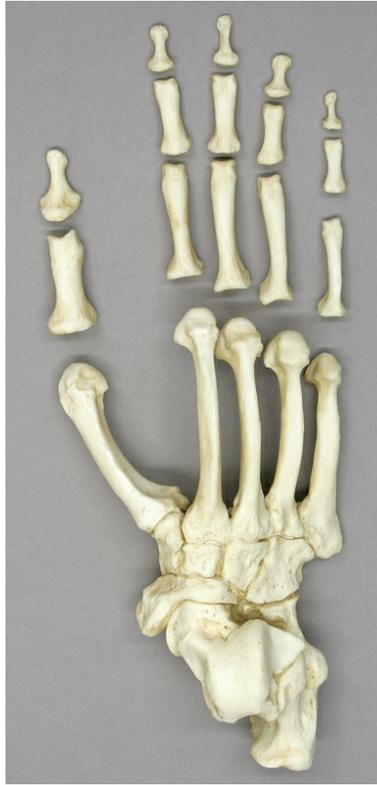

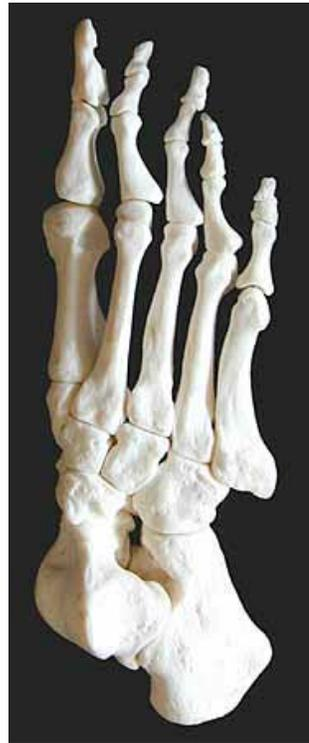

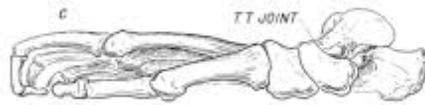

Fig. 1. Chimpanzee and human feet in medial view. A, chimpanzee foot in an arched position plantar-flexion about the transverse tarsal joint. B, human foot on the ground. C, chimpanzee foot on the ground; pronation with flexion about the transverse tarsal joint. T.T., transverse tarsal joint.

